

Endocrinopathies associated with midline cerebral and cranial malformations

Cristina Traggiai, MD, and Richard Stanhope, MD

We systematically reviewed a series of patients (n = 85) with midline cerebral and cranial malformations to correlate the endocrinopathy with the neuro-anatomic defect. Midline cleft lip and palate was associated not only with growth hormone deficiency (GHD) but also with diabetes insipidus (DI); holoprosencephaly and optic nerve hypoplasia with absence of the septum pellucidum had a similar incidence of GHD and DI. Optic nerve hypoplasia with absence of the septum pellucidum had the highest incidence of multiple pituitary endocrinopathies and of neonatal hypoglycaemia. Unilateral, although more commonly bilateral, optic nerve hypoplasia was associated with GHD. (J Pediatr 2002;140:252-5)

By the seventh week of intrauterine life, the cerebral gray matter undergoes a complex but orderly developmental process, with the production of neuronal and glial precursors and migration to their final destinations. Although Rathke's pouch has formed at the fourth week of gestation, it is only by 15 to 20 weeks' gestation that the adult form of the hypothalamus and the pituitary are capable of function. The main disorder of neuronal migration is schizencephaly (closed lip [type I] and open lip [type II]),^{1,2} a symmetric gray matter-lined cleft in the cerebral hemispheres.³ Holoprosencephaly (HO) is a condition in which the early forebrain fails to diverticulate and develops instead into a single, unpaired forebrain termed the holoprosen-

cephalon.⁴ It can be lobar (almost complete lobar and interhemispheric fissure formation), semilobar (incomplete, partial formation of the interhemispheric fissure), variant (heterotopic gray matter), or alobar (with a large holovertricle). Optic nerve hypoplasia (ONH), unilateral or bilateral, is a congenital anomaly and is characterized by the absence of ganglion cells at about 6 weeks' gestation,⁵⁻⁷ also by different frequency, size, and morphology of the optic nerve, optic disc, and retinal vessels (with the typical "double ring sign").⁸ When there is an association between ONH and cerebral hemispheric abnormality, 2 distinct pathogenic mechanisms (involving neuronal migration and axonal degeneration) coexist.⁹ De Morsier¹⁰

described the association between ONH and the absence of septum pellucidum (ASP), calling it septo-optic dysplasia (SOD). Hoyt et al¹¹ reported the association between SOD and hypopituitarism. Blethen and Weldon¹² coined the term septo-optic pituitary anomaly. SOD is defined as a combination of two of these features: ONH, ASP, and hypopituitarism. The condition is considered to be sporadic, but in one family, an abnormality in the pituitary development gene *HESX1* (possibly its involvement in the regulation of axon growth during neural development) has been described.¹³ We have attempted to correlate the anatomic lesion in children having midline cerebral and cranial defects with the pattern of endocrinopathy.

| | |
|------|---|
| ACC | Absence of corpus callosum |
| ASP | Absence of septum pellucidum |
| BNH | Bilateral optic nerve hypoplasia |
| CLAP | Cleft lip and palate |
| DI | Diabetes insipidus |
| GHD | Growth hormone deficiency |
| HH | Hypogonadotropic hypogonadism |
| HOL | Holoprosencephaly |
| MPHD | Multiple pituitary hormone deficiency (two or more deficiencies out of GH, TSH, ACTH, HH) |
| NH | Neonatal hypoglycemia |
| ONH | Optic nerve hypoplasia |
| SOD | Septo-optic dysplasia |
| UNH | Unilateral optic nerve hypoplasia |

From the Department of Paediatric Endocrinology, Great Ormond Street Hospital for Children, and The Middlesex Hospital (UCLH), London, United Kingdom.

Supported by the Child Growth Foundation and Novo Nordisk, United Kingdom.

Submitted for publication Feb 12, 2001; revisions received June 11, 2001, and Sept 26, 2001; accepted Nov 21, 2001.

Reprint requests: Richard Stanhope, MD, Institute of Child Health, 30 Guilford St, London WC1N 1EH, United Kingdom.

Copyright © 2002, Mosby, Inc. All rights reserved.

0022-3476/2002/\$35.00 + 0 9/22/121822

doi:10.1067/mpd.2002.121822

PATIENTS AND METHODS

We have performed a retrospective study of 85 patients (50 boys and 35 girls) with midline cerebral defects who were referred to a pediatric endocrine clinic. The reasons for referral are

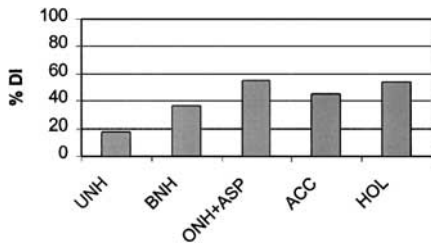

Fig 1. Percentage of patients with midline cerebral malformations having DI.

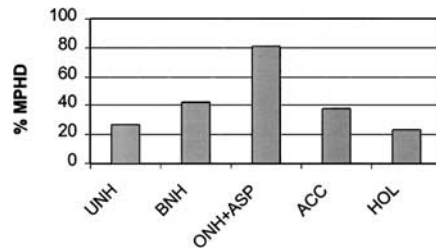

Fig 2. Percentage of patients with midline cerebral malformations having MPHHD.

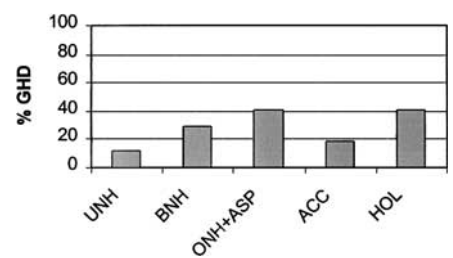

Fig 3. Percentage of patients with midline cerebral malformations having GHD.

shown in the Table in *The Journal of Pediatrics Online* (Available at: <http://www.mosby.com/jpedso>). We recorded the height, expressed as standard deviation score according to the UK growth references.¹⁴ Patients were classified as having ≥ 1 midline brain and cranial defect, ONH (unilateral and bilateral), ONH plus absence of septum pellucidum (ASP), absence of corpus callosum (ACC), holoprosencephaly (HOL), or cleft lip and palate (CLAP) with or without pituitary dysfunction. Data analyzed included ophthalmologic examination, computed tomography or magnetic resonance imaging, presence of neonatal hypoglycemia (level of blood sugar < 2.6 mmol/L, asymptomatic or symptomatic), abnormalities of genitalia (micropenis, cryptorchidism, hypospadias) in boys, indicative of congenital gonadotrophin deficiency, and dynamic endocrine function testing. We only investigated patients who had symptoms or signs of endocrine disease. Somatotrophic, thyrotrophic, gonadotrophic function, and corticotrophic reserve were assessed by using spontaneous responses and stimulation test with glucagon or insulin, luteinizing hormone-releasing hormone, and thyrotrophin-releasing hormone; these protocols were according to Hughes,¹⁵ age-appropriate normal ranges for stimulated luteinizing hormone levels were those cited by Roger et al¹⁶ and thyroid-stimulating hormone responses were assessed according to Vanderschueren-Lodeweyckx.¹⁷ Patients 12, 59, and 64 were investigated because of persistent hypoglycemia. Pa-

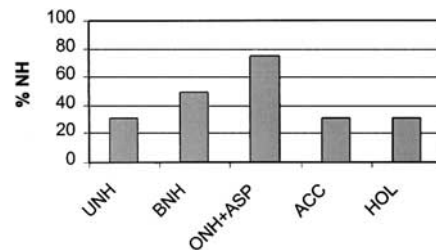

Fig 4. Percentage of patients with midline cerebral malformations having had persistent NH.

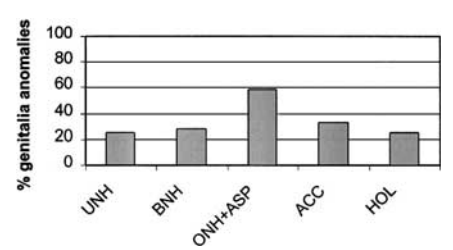

Fig 5. Percentage of patients with midline cerebral malformations having genitalia anomalies because of HH.

tients 81 and 83 had a normal growth velocity and were not investigated. Patient 30 died at 5 months of age, before endocrine testing could be arranged. Patients 19, 37, 38, 67, and 70 were investigated and found to have no endocrinopathy. Posterior pituitary function was defined according to the presence or absence of central diabetes insipidus (DI). All patients with polyuria and polydipsia underwent a water deprivation test to confirm deficient vasopressin secretion; patients who were asymptomatic were tested with an early morning paired serum and urine osmolality. Statistical measurements were performed with the χ^2 test.

RESULTS

Clinical and auxologic data are presented in the Table (see *The Journal of Pediatrics Online*); 16 patients had neonatal hypoglycemia. Varying anatomic abnormalities could be associated with specific endocrinopathies. Patients with CLAP were distributed in all midline anatomic groups, with the exception of ONH with

ASP (normal 48%; multiple defects of cerebral anomalies 26%; HOL 21%; ACC 5%). Midline CLAP was associated not only with GHD but also with DI. Patients with HOL had a greater percentage of combined anterior and posterior hormone defects (with an increasing percentage having DI and a decreasing percentage having anterior pituitary defects). Despite the fact that patients with HOL had a high incidence of DI ($P < .01$; Fig 1), they did not have such a high incidence of multiple pituitary hormone deficiency (MPHD) (≥ 2 deficiencies of GH, thyroid-stimulating hormone, adrenocorticotropic hormone, and hypogonadotropic hypogonadism (HH), Fig 2). By definition, all children with ONH with ASP had SOD, but SOD also included those with unilateral optic nerve hypoplasia (UNH) and bilateral optic nerve hypoplasia (BNH) having an endocrinopathy. Fifty-nine percent had anterior pituitary hormone deficiency (28% isolated; 31% multiple or MPHHD), 13% had DI (2% isolated, 11% associated with anterior pituitary abnormalities). Adrenocorticotropic hormone and gonadotrophin insufficiency was probably

associated with the higher incidence of neonatal hypoglycemia and high genitalia abnormalities, respectively, in the patients with ONH plus ASP. Although there was a spectrum of neuroanatomic defects, the deficiency most commonly associated in patients with ONH with ASP was MPH ($P < .01$). In addition, these patients commonly had DI. The majority of patients with ASP had hormonal deficiency ($P < .01$). Patients with ONH with ASP and ONH with intact septum (both unilateral and bilateral) had the same percentage of endocrine dysfunction.

In children with single malformations, we observed that GH was the most frequent pituitary hormone affected; our patients with ONH, HOL, and ACC had the same percentage of genital abnormalities and GHD, which was predominantly in patients with ASP. In the patients with GHD (Fig 3), the majority had ONH with ASP or HOL (42% each). However, MPH was much more common in patients with ONH combined with ASP (81%, Fig 2), and this explains why neonatal hypoglycemia (Fig 4), as well as genital abnormality from HH (Fig 5), were more common in this group. In the patients with isolated GHD, there was almost an equal proportion between unilateral and bilateral ONH (UNH 21%; BNH 25%). However, the group with BNH more commonly had MPH (UNH 27%; BNH 42%). The most common radiologic abnormality in the patients with DI was ONH with ASP (55%) and HOL (54%) (Fig 1), although the incidence of DI in UNH was 18%. Evolving endocrinopathies were common and occurred in 48% of the patients (Table, *The Journal of Pediatrics Online*).

DISCUSSION

We have reviewed a series of patients with midline cranial and intracranial defects and correlated the neuroanatomy with the endocrinopathy. Our study

confirms previous reports that posterior pituitary ectopia is a sensitive and specific neuroradiologic marker for anterior pituitary hormone deficiency.¹⁸ Because SOD implies the likelihood of an endocrinopathy as part of its definition (2 features of ONH, ASP, and pituitary endocrinopathy), we have not used this term to describe anatomic abnormalities. The septum pellucidum is frequently present in SOD. Huseman et al¹⁹ indicated that the presence or ASP gave no indication of possible endocrine dysfunction,¹⁹ which is in contrast with our data. Thinning of the corpus callosum predicted the clinical finding of neurodevelopmental deficits only in patients who had associated cerebral hemispheric abnormalities on magnetic resonance imaging,¹⁸ but we were unable to comment on the endocrine outcome because only 2 of 22 patients with ACC had this as an isolated finding. The finding of hypothalamic pituitary dysfunction is probably a manifestation of a midline defect that involves the anterior hypothalamus.²⁰ Varying morphologic defects could produce any endocrine abnormality but our patients were selected because they were referred to an endocrinologist.

DI is usually secondary to a structural abnormality. The mechanism of osmotic regulation may be related to a failure of hypothalamic function affecting osmoreception, as well as a deficiency of vasopressin.^{21,22} We found that CLAP were associated not just with GHD but also with DI. Unilateral ONH was associated with the development of GHD, whereas bilateral ONH was more likely to be associated with panhypopituitarism.

Children with SOD have a different pattern of endocrinopathy, depending on whether the septum pellucidum is present or absent. Although children with ONH combined with ASP and children with HOL had an equal incidence of having GHD plus DI, children with ONH with ASP had the highest incidence of combined anterior and posterior pituitary failure, which may ac-

count for the high mortality rate in children with SOD compared with children with GHD.²³ It probably explains why ONH with ASP has a high incidence of neonatal hypoglycemia and hypogonadotropic hypogonadism. It also explains why the only midline intracranial malformation to be defined as a combination of anatomic and endocrine abnormalities is SOD.

The extent of the cerebral malformation does not always correlate with the severity of the endocrinopathy. Therefore, patients with midline cranial and intracranial malformations should be carefully assessed and followed from early childhood because of the risk of developing hormonal dysfunction. Hormone dysfunction may evolve with time, as indeed 48% of our patients were documented as having evolving endocrinopathies (79% of patients with an endocrinopathy).²⁴ Patients with CLAP or UNH should be assessed and followed in the same manner, although the risk of an associated endocrinopathy is less.

REFERENCES

1. Yakovlev PI, Wadsworth RC. Schizencephalies: a study of the congenital clefts in the cerebral mantle. I. Clefts with fused lips. *J Neuropathol Exp Neurol* 1946;5:116-30.
2. Yakovlev PI, Wadsworth RC. Schizencephalies: a study of the congenital clefts in the cerebral mantle. II. Clefts with hydrocephalus and lips separated. *J Neuropathol Exp Neurol* 1946;5:169-206.
3. Barkovich AJ. *Pediatric neuroimaging*. New York: Raven Press; 1995. p. 203-30.
4. DeMyer W, Zeman W. Alobar holoprosencephaly (arhinencephaly) with median cleft lip and palate: clinical, electroencephalographic and nosologic considerations. *Confinia Neurologica* 1963;23:1.
5. Frisen I, Holmegaard L. Spectrum of optic nerve hypoplasia. *Br J Ophthalmol* 1978;62:7-15.
6. O'Dwyer JA, Newton TH, Hoyt WF. Radiologic features of septo-optic dysplasia: de Morsier syndrome. *Am J Neuroradiol* 1980;1:443-7.

7. Keltner JL. The disc that really isn't (hypoplastic disc syndrome). *Surv Ophthalmol* 1985;29:349-54.
8. Hotchkiss ML, Green WR. Optic nerve aplasia and hypoplasia. *J Pediatric Ophthalmol Strabismus* 1979; 16:225-40.
9. Barkovich AJ, Lyon G, Evrard P. Formation, maturation and disorders of white matter. *Am J Neuroradiol* 1992; 13:447-61.
10. De Morsier G. Etudes sur les dysraphies cranio-encephaliques: III. Agenesie du septum pellucidum avec malformation du tractus optique: la dysplasie septo-optique. *Scweiz Arch Neurol Psychiatr* 1956;77: 267-92.
11. Hoyt WF, Kaplan SL, Grumbach MM, Glaser JS. Septo-optic dysplasia and pituitary dwarfism. *Lancet* 1970;1: 893-4.
12. Blethen SL, Weldon VV. Hypopituitarism and septooptic "dysplasia" in first cousins. *Am J Med Genet* 1985;21:123-9.
13. Dattani MT, Martinez Barbera JP, Thomas PQ, Brickman JM, Gupta R, Wales JKH, et al. HESX1: a novel gene implicated in a familial form of septo-optic dysplasia. *Acta Paediatr Suppl* 1999;433:49-54.
14. Freeman JV, Cole TJ, Chinn S, Jones PRM, White EM, Preece MA. Cross sectional stature and weight reference curves for the UK, 1990. *Arch Dis Child* 1995;73:17-24.
15. Hughes IA. Handbook of endocrine tests in children. Bristol: John Wright; 1986.
16. Roger M, Lahlou N, Lindner D, Chaussain JL. Gonadotropin-releasing hormone testing in Pediatrics. In: Ranke M, editor. Functional endocrinologic diagnostics in children and adolescents. Mannheim (Germany): J and J Verlag; 1992. p. 229-47.
17. Vanderschueren-Lodeweyckx M. Thyroid function tests. In: Ranke M, editor. Functional endocrinologic diagnostics in children and adolescents. Mannheim (Germany): J and J Verlag; 1992. p. 37-60.
18. Brodsky MC, Glasier CM. Optic nerve hypoplasia. Clinical significance of associated central nervous system abnormalities on magnetic resonance imaging. *Arch Ophthalmol* 1993;111:66-74.
19. Huseman CA, Kelch RP, Hopwood NJ, Zipf WB. Sexual precocity in association with septo-optic dysplasia and hypothalamic hypopituitarism. *J Pediatr* 1978;92:748-53.
20. Baylis PH. Understanding the cause of idiopathic cranial DI: a step forward. *Clin Endocrinol* 1994;40:171-2.
21. Abernethy LJ, Qunibi MA, Smith CS. Normal MR appearances of the posterior pituitary in central diabetes insipidus associated with septo-optic dysplasia. *Pediatr Radiol* 1997;27:45-7.
22. Masera N, Grant DB, Stanhope R, Preece MA. Diabetes insipidus with impaired osmotic regulation in septo-optic dysplasia and agenesis of the corpus callosum. *Arch Dis Child* 1994;70:51-3.
23. Wilton P, Albertsson-Wikland K, Chatelain P, Cutfield W, Price DA, Ranke MB. Mortality in GH treated children. Experience of KIGS. *Horm Res* 1998;50:29.
24. Stanhope R, Preece MA, Brook CGD. Hypoplastic optic nerves and pituitary dysfunction: a spectrum of anatomical and endocrine abnormalities. *Arch Dis Child* 1983;59:111-4.

ON THE MOVE?

Send us your new address at least six weeks ahead

Don't miss a single issue of the journal! To ensure prompt service when you change your address, please photocopy and complete the form below.

Please send your change of address notification at least six weeks before your move to ensure continued service. We regret we cannot guarantee replacement of issues missed due to late notification.

JOURNAL TITLE:

Fill in the title of the journal here. _____

OLD ADDRESS:

Affix the address label from a recent issue of the journal here.

NEW ADDRESS:

Clearly print your new address here.

Name _____

Address _____

City/State/ZIP _____

COPY AND MAIL THIS FORM TO:

Mosby
Subscription Customer Service
6277 Sea Harbor Dr
Orlando, FL 32887

OR FAX TO:

407-363-9661



OR PHONE:

800-654-2452
Outside the US, call
407-345-4000

Table. Auxologic, clinical, and radiologic data

| Patients (N) | Age at dx (y) | Cause and age of referral (y) | Ht SDS at referral | Genitalia abnormality in boys |
|--------------|---------------|---------------------------------|--------------------|-------------------------------|
| 1 | 0.05 | Polydipsia (0.05) | 3.86 | MP |
| 2 | 0.1 | Midline defect (0.9) | -1.37 | |
| 3 | 0.1 | Midline defect (7.5) | -0.77 | |
| 4 | 0.1 | Midline defect (1.3) | -2.08 | |
| 5 | 0.1 | Midline defect (0.1) | -4.24 | |
| 6 | 0.1 | Midline defect (6) | -1.27 | |
| 7 | 0.1 | Midline defect (2.3) | -1.30 | CR |
| 8 | 0.1 | Midline defect (5.3) | -0.70 | |
| 9 | 0.1 | Polydipsia, (0.1) | | |
| | | Midline defect | -2.18 | |
| 10 | 0.1 | Polydipsia (2.7) | -0.53 | |
| 11 | 0.1 | Polydipsia (1.2) | 0.59 | |
| 12 | 0.1 | Hypoglycemia (0.1) | 2.45 | |
| 13 | 0.1 | Hypoglycemia (0.1) | -1.23 | |
| 14 | 0.1 | Hypoglycemia (0.1) | -1.71 | |
| 15 | 0.1 | Hypoglycemia (0.8) | | |
| | | Midline defect | -3.15 | CR |
| 16 | 0.1 | Short stature (1) | -4.17 | |
| 17 | 0.1 | Short stature (4.1) | -2.77 | |
| 18 | 0.1 | Short stature (1) | 0.42 | |
| 19 | 0.1 | Short stature (7) | -3.25 | MP |
| 20 | 0.1 | Short stature (11) | -2.43 | |
| 21 | 0.1 | Short stature (13) | -1.37 | |
| 22 | 0.1 | Short stature (3) | -3.56 | MP,CR |
| 23 | 0.1 | Short stature (11) | | |
| | | Midline defect | -4.23 | |
| 24 | 0.1 | Congenital hypothyroidism (0.1) | -1.23 | |
| 25 | 0.2 | Polydipsia (0.2) | -3.50 | MP,CR,HS |
| 26 | 0.2 | Hypoglycemia (0.2) | -0.71 | |
| 27 | 0.2 | Hypoglycemia (0.2) | -3.50 | |
| 28 | 0.2 | Midline defect (1.7) | 1.15 | |
| 29 | 0.2 | Midline defect (0.8) | -0.02 | |
| 30 | 0.3 | Midline defect (0.3) | -3.56 | |
| 31 | 0.3 | Midline defect (0.3) | -2.47 | |
| 32 | 0.3 | Midline defect (4) | -1.48 | |
| 33 | 0.3 | Polydipsia (0.3) | -3.56 | |
| 34 | 0.3 | Polydipsia (3.8) | -1.75 | |
| 35 | 0.3 | Polydipsia (1) | -1.66 | |
| 36 | 0.4 | Midline defect (0.8) | -0.90 | |
| 37 | 0.5 | Short stature (5.2) | -2.02 | |
| 38 | 0.5 | Short stature (9.9) | -2.61 | |
| 39 | 0.5 | Short stature (9.8) | | |
| | | Genitalia anomalies | -0.94 | MP,CR |
| 40 | 0.5 | Midline defect (0.5) | -1.68 | |
| 41 | 0.5 | Hypoglycemia (0.5) | 0.004 | |
| 42 | 0.5 | Hypoglycemia (8) | -3.27 | MP |
| 43 | 0.6 | Short stature (3) | 0.19 | |

| Midline defect | Pituitary morphology on MRI | Type and age of dx of hormonal deficiency (age, y) |
|--|---|--|
| BNH, ASP, ACC ACC, HOL CLAP CLAP | Ectopic posterior, no stalk | TSH (0.05), DI (0.05) |
| BNH, ASP, ACC, HOL CLAP CLAP HOL | | TSH (0.4), ACTH (0.4) |
| ACC, HOL, CLAP HOL, CLAP UNH, ASP, ACC, CLAP | Small | TSH (0.1), ACTH (0.1), HH (12), DI (0.1) DI (2.7) |
| UNH, ASP UNH, ASP | Absent, no stalk Ectopic posterior | GH (1.3), TSH (0.4), ACTH (0.2) GH (1.8), TSH (0.1), ACTH (0.1), HH (0.2) |
| BNH, ASP | No stalk, small No stalk, small | GH (1.5), TSH (3.5), ACTH (0.1), HH (0.1) |
| UNH, ASP, CLAP CLAP CLAP ACC, HOL, CLAP CLAP HOL, CLAP CLAP ACC, CLAP | Small Ectopic posterior | GH (1.5) GH (5) GH (4.1) GH (1) GH (7) GH (5.3) |
| CLAP UNH, ASP ACC, HOL, CLAP BNH, ASP BNH, ASP | Empty sella No stalk, no posterior | HH (16.7) TSH (0.1) HH (11), DI (0.2) GH (0.2), TSH (0.2), ACTH (0.2), PP (7) GH (3), ACTH (0.2) |
| BNH, ASP BNH, HOL HOL, CLAP BNH, ASP BNH, ASP ACC, HOL BNH, ASP, ACC UNH, HOL BNH, ASP BNH, ASP, ACC BNH | Absent Small No stalk, small Ectopic posterior No stalk, small Ectopic posterior, no stalk | GH (4.1) GH (3.8), TSH (3.8), ACTH (3.8), DI (3.8) GH (1.9) |
| UNH, ASP BNH BNH UNH, ASP, ACC BNH, ASP | | GH (11), HH (11) GH (8), TSH (8), ACTH (8), DI (8) |

Table—cont'd

| Patients (N) | Age at dx (y) | Cause and age of referral (y) | Ht SDS at referral | Genitalia abnormality in boys |
|--------------|---------------|-------------------------------|--------------------|-------------------------------|
| 44 | 0.7 | Midline defect (1.8) | -0.96 | |
| 45 | 0.7 | Midline defect (0.7) | 2.86 | CR |
| 46 | 0.7 | Short stature (2) | -2.19 | |
| 47 | 0.8 | Polydipsia (0.8) | 1.72 | |
| 48 | 0.8 | Polydipsia (0.8) | -3.58 | |
| 49 | 0.8 | Short stature (0.8) | -3.00 | |
| 50 | 0.8 | Hypoglycemia (0.8) | | |
| | | Midline defect | -1.61 | CR |
| 51 | 0.8 | Midline defect (0.8) | 1.73 | |
| 52 | 1 | Midline defect (9.6) | 1.08 | |
| 53 | 1 | Midline defect (1) | 0.30 | |
| 54 | 1 | Short stature (4) | -1.92 | |
| 55 | 1 | Short stature (5) | -2.44 | |
| 56 | 1 | Short stature (15) | -3.50 | |
| 57 | 1 | Short stature (9) | -0.55 | CR,HS |
| 58 | 1 | Polydipsia (1) | -2.49 | |
| 59 | 1 | Hypoglycemia (3.4) | 2.70 | |
| 60 | 1.1 | Midline defect (1.1) | -1.98 | |
| 61 | 1.3 | Short stature (4) | -4.31 | |
| 62 | 1.3 | Midline defect (7.8) | 0.63 | |
| 63 | 1.3 | Midline defect (1.3) | -0.98 | |
| 64 | 1.5 | Hypoglycemia (1.5) | 1.29 | |
| 65 | 1.5 | Polydipsia (1.5) | -1.75 | |
| 66 | 1.7 | Midline defect (1.7) | -0.32 | |
| 67 | 2 | Short stature (11) | -2.51 | |
| 68 | 2.4 | Midline defect (2.4) | 0.13 | MP |
| 69 | 2.5 | Midline defect (3) | -1.81 | HS |
| 70 | 2.6 | Short stature (2.6) | -2.38 | HS |
| 71 | 3 | Short stature (3) | 0.13 | |
| 72 | 3.5 | Short stature (3.5) | -0.86 | |
| 73 | 3.5 | Short stature (3.5) | -1.85 | |
| 74 | 4 | Midline defect (4.9) | 1.14 | |
| 75 | 4 | Hypoglycemia (4) | -2.40 | CR |
| 76 | 4.6 | Midline defect (4.6) | 0.22 | |
| 77 | 5 | Midline defect (5) | -1.02 | |
| 78 | 5 | Short stature (7.8) | -6.94 | |
| 79 | 6.2 | Midline defect (6.2) | 0.75 | |
| 80 | 6.6 | Midline defect (6.6) | 1.07 | |
| 81 | 8 | Short stature (8) | -2.23 | |
| 82 | 10 | Short stature (10) | -0.03 | |
| 83 | 13 | Short stature (13) | -2.30 | |
| 84 | 13 | Short stature (13) | -3.59 | |
| 85 | 13.1 | Short stature (13.1) | -3.21 | |

dx, Diagnosis; *SDS*, standard deviation score; *MRI*, magnetic resonance imaging; *MP*, micropenis; *CR*, cryptorchidism; *HS*, hypospadias.

| Midline defect | Pituitary morphology on MRI | Type and age of dx of hormonal deficiency (age, y) |
|---|---|---|
| | Empty sella | GH (2) |
| UNH, ASP ACC, HOL HOL, CLAP BNH, ASP ACC, HOL | | GH (3.3), DI (0.8) GH (3.8), ACTH (3.8), HH (13), DI (0.8) GH (2) |
| BNH, ASP, ACC BNH, ASP ASP, ACC, HOL BNH, ASP, HOL BNH, ASP, HOL UNH, ASP UNH, ASP | Small No stalk No posterior Empty sella Ectopic posterior No stalk, small | GH (2.8), TSH (0.8), ACTH (0.8) HH (10) DI (4.2) GH (4) GH (6.2), TSH (6.2), ACTH (6.2), HH (10.7), DI (6.2) GH (15), ACTH (15), DI (15) |
| ACC BNH, ASP BNH, ASP, HOL UNH, ASP UNH, HOL UNH, ASP BNH BNH, ASP, ACC UNH, ASP, ACC, HOL UNH, ASP HOL UNH, ASP, HOL HOL | No stalk | GH (9), ACTH (9) on stress, HH (12.5) GH (1), TSH (3), ACTH (3) GH (4) GH (1.1) |
| UNH, ASP BNH BNH, ASP, ACC UNH, ASP, ACC, HOL UNH, ASP HOL UNH, ASP, HOL HOL | Absent, ectopic posterior | ACTH (7.8) GH (1.5), TSH (1.5), ACTH (1.5) GH (2.2), ACTH (2.2) |
| UNH, ACC, HOL UNH, ASP, ACC, HOL UNH, ASP ACC, HOL UNH BNH, ASP UNH, ASP BNH | Ectopic posterior No stalk, small Empty sella Ectopic posterior, no stalk Empty sella | GH (5.5), TSH (3), ACTH (7), HH (8) GH (4.6), TSH (3.6), ACTH (5.8) GH (6) GH (4.1) |
| UNH BNH, ASP UNH, ASP BNH | Empty sella Small No stalk, small No posterior | GH (5), TSH (4), ACTH (4) GH (7.8) |
| BNH, ASP UNH UNH UNH, ASP | Ectopic posterior No stalk, small | GH (10), TSH (10), ACTH (10), HH (10) |
| ACC, HOL BNH, ASP ASP, HOL | Absent, ectopic posterior | GH (13.1), HH (13.1) |